

International Journal of Dental Science and Innovative Research (IJDSIR)

IJDSIR : Dental Publication Service Available Online at: www.ijdsir.com

Volume – 3, Issue – 1, February - 2020, Page No. : 306 - 309

Cone beam computed tomographic analysis of furcation groove of maxillary first premolar – an invitro study ¹Dr Remya M, Assistant professor, Amrita School of Dentistry, Kochi – 682041 ²Dr Pallavi Chandran , Assistant professor , Amrita School of Dentistry , Kochi – 682041 Corresponding Author: Dr Remya M, Assistant professor, Amrita school of dentistry , Kochi – 682041 Citation of this Article: Dr Remya M, Dr Pallavi Chandran, "Cone beam computed tomographic analysis of furcation groove of maxillary first premolar – an invitro study", IJDSIR- February - 2020, Vol. – 3, Issue -1, P. No. 306 – 309. Copyright: © 2020, Dr Remya M, et al. This is an open access journal and article distributed under the terms of the creative commons attribution noncommercial License. Which allows others to remix, tweak, and build upon the work non commercially, as long as appropriate credit is given and the new creations are licensed under the identical terms. Type of Publication: Original Research Article

Conflicts of Interest: Nil

Abstract

Aim: To assess the presence of furcation groove on maxillary first premolar using cbct.

Materials and methods: 125 extracted maxillary first premolars were selected and scanned using cbct. Presence of a furcation groove/developmental depression on the palatal aspect of the buccal root in two-rooted teeth was recorded.

Results: A furcation groove/developmental depression on the palatal aspect of the buccal root was observed in 25 teeth among the 81 teeth that had two separate roots.

Conclusion: Complex root anatomy makes the treatment procedures difficult. Presence of groove must be taken into account during endodontic and periodontal procedures.

Keywords: Furcation groove, CBCT, Maxillary First Premolar

Introduction

Cone beam computed tomographic analysis of furcation groove maxillary first premolar – an invitro study

Complexities of root canal systems frequently present serious complication. Lack of knowledge of these anatomies will lead to procedural errors. Many studies show developmental variations, the presence of a groove or invagination on the furcation aspect of the buccal root of maxillary premolars. This groove is termed as developmental depression [1] or buccal furcation groove [2] or furcal concavity [3]. Deeper and larger the furcation groove more will be internal anatomic variation. Groove starts apical to furcation extend upto 5.38 mm and ends towards apex. [3] This groove often leads to plaque accumulation. Variations in dentin width should be considered in the treatment of maxillary first premolar. Studies shows that palatal wall in unprepared roots is on average less than 1mm, so it is important in root canal instrumentation and post space preparation.

Cbct was used to study the furcation groove as it provide a three dimensional image. According to Kim et al - CBCT scans can enhance the understanding of root canal anatomy, with the potential of improving the outcome of endodontic treatment. Thus, the present study was conceived to evaluate by CBCT, the presence of furcation groove of maxillary first premolar in a Kerala population.

Materials and methods

125 extracted maxillary first premolars were selected using criteria as described by Wheeler. Teeth's were arranged in a template [Fig. 1]. CBCT scans of the teeth were taken using Kodak Carestream CS 9300 machine and the scans were assessed by a single investigator. [Fig 2]

Presence of a furcation groove/developmental depression on the palatal aspect of the buccal root in two-rooted teeth was recorded.

Results

Of the 125 first premolar teeth studied, 110 teeth had two roots and 15 teeth had single root. Of the two rooted premolars, 81 teeth had two separate roots while 29 teeth had fused roots. A furcation groove/developmental depression on the palatal aspect of the buccal root was observed in 25 teeth among the 81 teeth that had two separate roots. [Fig 3a, 3b]

Discussion

Few anatomical studies shows the presence of furcation grooves. Presence of furcation groove is seen in about 62-100% of cases according to different authors.[4-6]

Lammertyn et al (2009)described it as а developmental depression or furcal concavity that starts at a point just apical to the bifurcation and disappears toward the apex. Concavity on the furcal aspect of furcation groove provides a kidney shape cross section. This groove has major clinical challenge in endodontic, prosthetic, and periodontal procedures. According to Tamse et al the furcal groove is a morphologic and not a development entity. In the present study among the 81 teeth's 30.8% of tooth showed furcation groove on palatal aspect of buccal root which could pose a risk during root canal treatment [7] The presence of groove could be due to the partial formation of two buccal roots during development of the tooth.[8] Tamse et al found that the concavities reach a maximum value of 0.40 mm at a mean distance of 1.18 mm from the furcation, 5.3 mm from the apex, and a mean distance of 0.81 ± 0.24 mm from the invagination to the canal wall.[12] This distance of $0.81 \pm$ 0.24 mm and the shape of the canal contradict any circular-shaped post space preparation at that level.[9] Post must not extend more than 6.5 mm from the CEJ, as the groove begins with a mean of 5.5 ± 1.05 mm from the CEJ. Highly significant correlation between the length of the tooth and the end of the groove: as tooth length increases, the groove lengthens and ends further from the CEJ. The length, depth, location, and width of the lingual dentin thickness of the groove vary in relation to tooth length, bifurcation, and CEJ. Reducing the width during root canal instrumentation can lead to perforation or vertical root fracture.[10] The maxillary premolars are also a "key risk" teeth among periodontists.[11] Presence of groove and concavities lead to more retention of plaque and calculus. These grooves may lead to periodontal attachment loss thus leading to periodontal disease.

Conclusion

Outcome of endodontic treatment depends on highly variable root canal anatomy. Therefore clinician should be aware about the complex anatomy to reduce the procedural errors.

References

- Booker BW, Loughlin DM. A morphologic study of the mesial root surface of the adolescent maxillary first bicuspid. J Periodontol 1985;56:666–70
- Joseph I, Varma BBR, Bhat KM. Clinical significance of furcation anatomy of the maxillary first premolar: a biometric study on extracted teeth. J Periodontol 1996;67:386–9

Dr Remya M, et al. International Journal of Dental Science and Innovative Research (IJDSIR)

- Mattuella LG, Mazzoccato G, Vier FV, So´ MV. Root canals and apical foramina of the buccal root of maxillary first premolars with longitudinal sulcus. Braz Dent J 2005;16:23–9.
- Gutman JL. The dentin root complex: anatomic and biologic considerations in restoring endodontically treated teeth. J Prosthet Dent 1992;67:458–66.
- Walton RE, Torabinejad M. Principles and practice of endodontics. Philadelphia: WB Saunders Co; 2002: 172.
- Matthews D, Tabesh M. Detection of localized toothrelated factors that predispose to periodontal infections. Periodontol 2000;2004(34):136–50.
- Tamse A, Katz A, Pilo R. Furcation groove of buccal root of maxillary first premolars: a morphometric study. J Endod 2000;26:87–90
- Gher M, Vernino AR. Root morphology :clinical significance in pathogenesis and treatment of periodontal disease.J Am Dent Assoc 1980;101:627-33
- 9. Pilo R, Corcino G, Tamse A. Residual dentin thickness in mandibular premolars prepared with hand and rotatory instruments. J Endodon 1998;2:401
- Axelsson P. New ideas and advancing technology in prevention and non-surgical treatment of periodontal disease. Int Dent J 1993;43:223-38
- Al-Shahran M S, Al-Sudani D. Microcomputed tomographic analysis of the furcation grooves of maxillary first premolars. Annali di Stomatologia 2013; IV (1): 142-148

Legends Figures

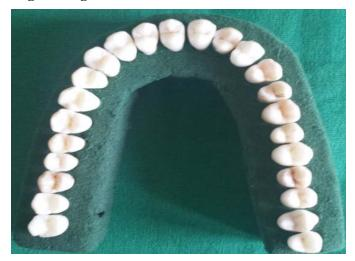

Fig 1 : samples arranged in template



Fig 2: CBCT scan



Fig 3 a



